

Skin tears

Diego Backaert - Home Care Nurse
Aalst - Belgium



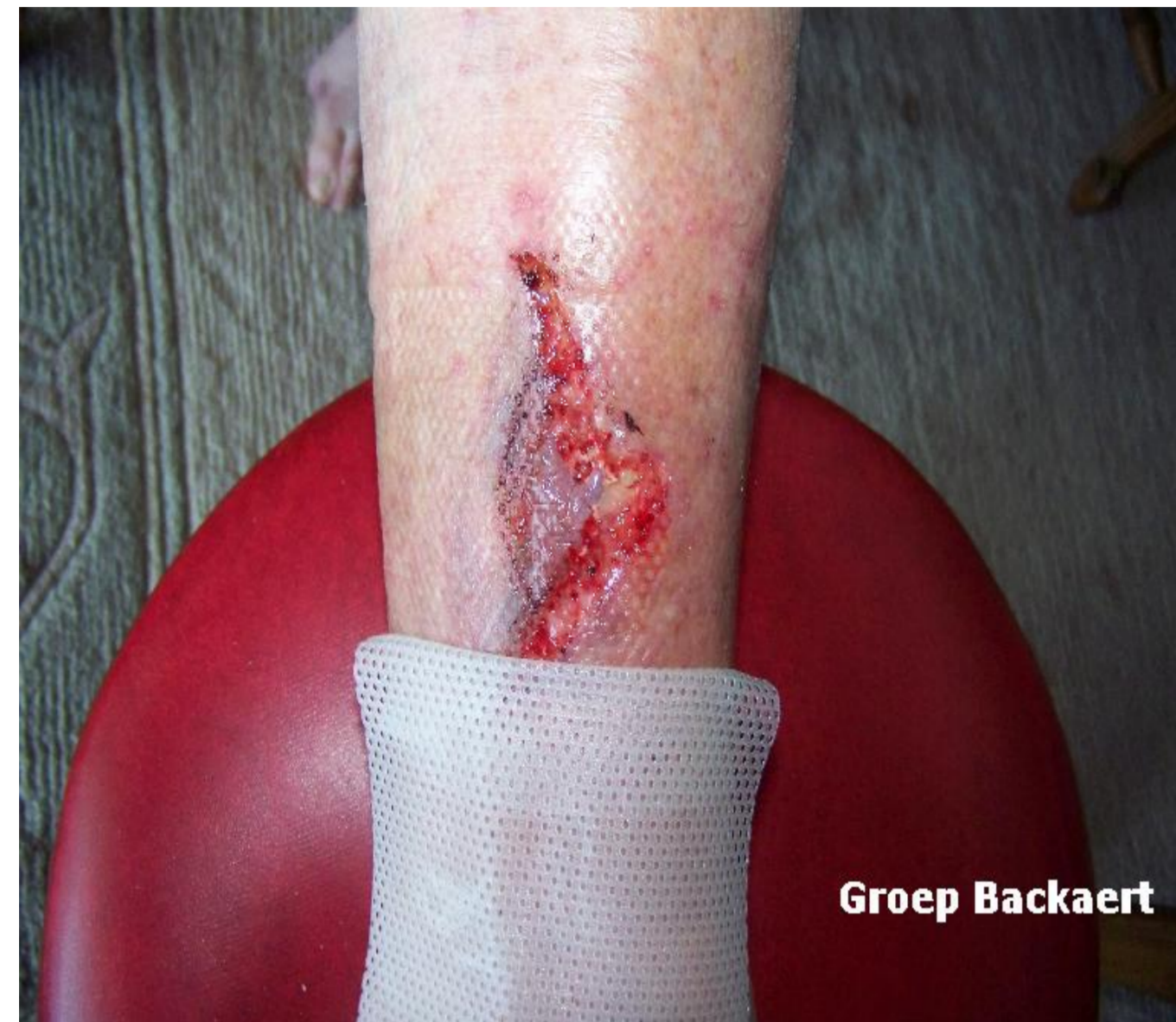

11/5/2008 - Leg Skin Tear, Grade 2
Flaminal® Hydro in combination with Mepitel®
(silicone dressing)

T: Red -yellow wound bed - 11cm long

I: Low risk of infection

M: Moderate exudate

E: No maceration



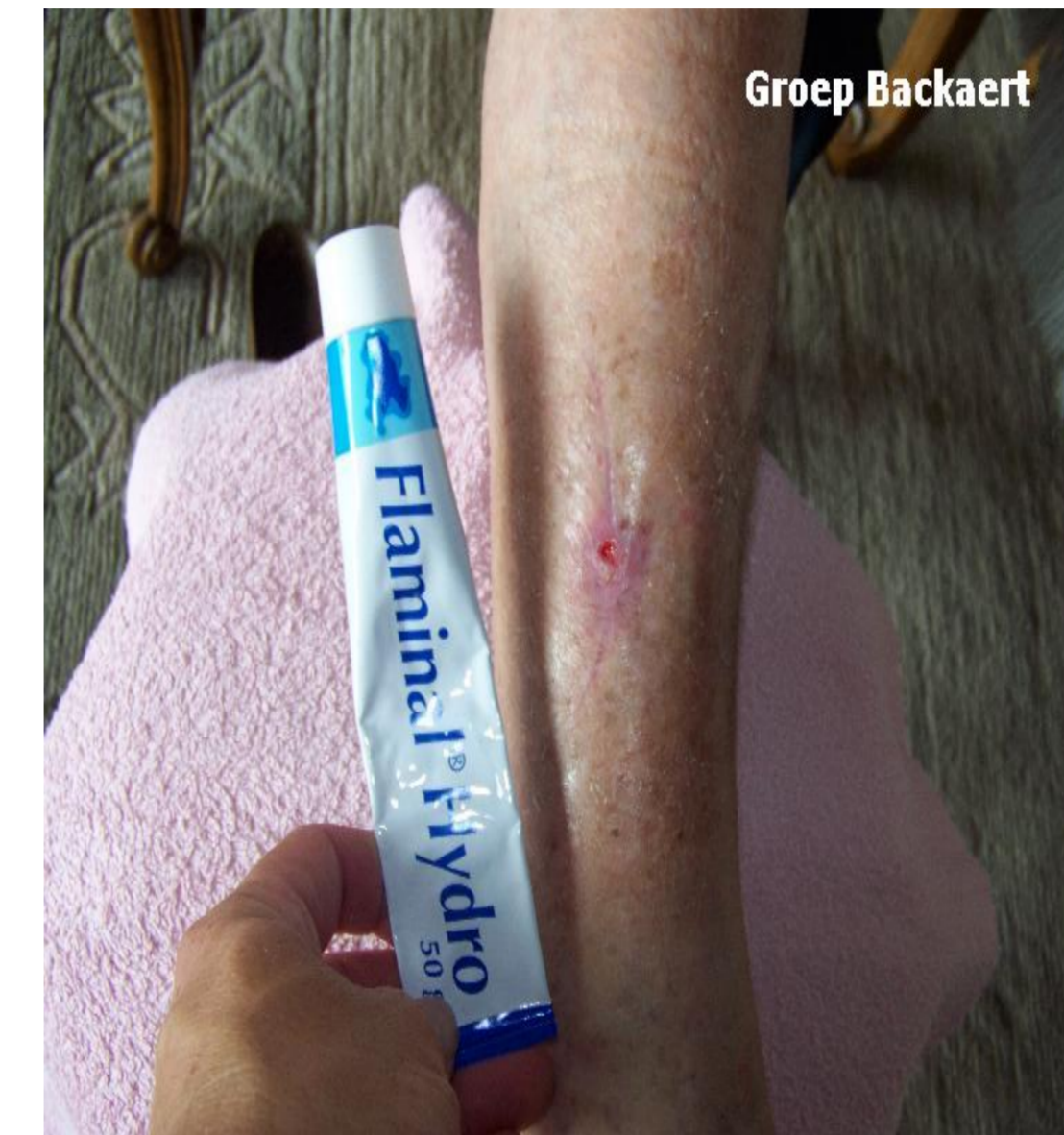

24/7/2008

T: Good granulation - red wound bed -
4cm long

I: No infection

M: Moderate exudate

E: No maceration

Good healing



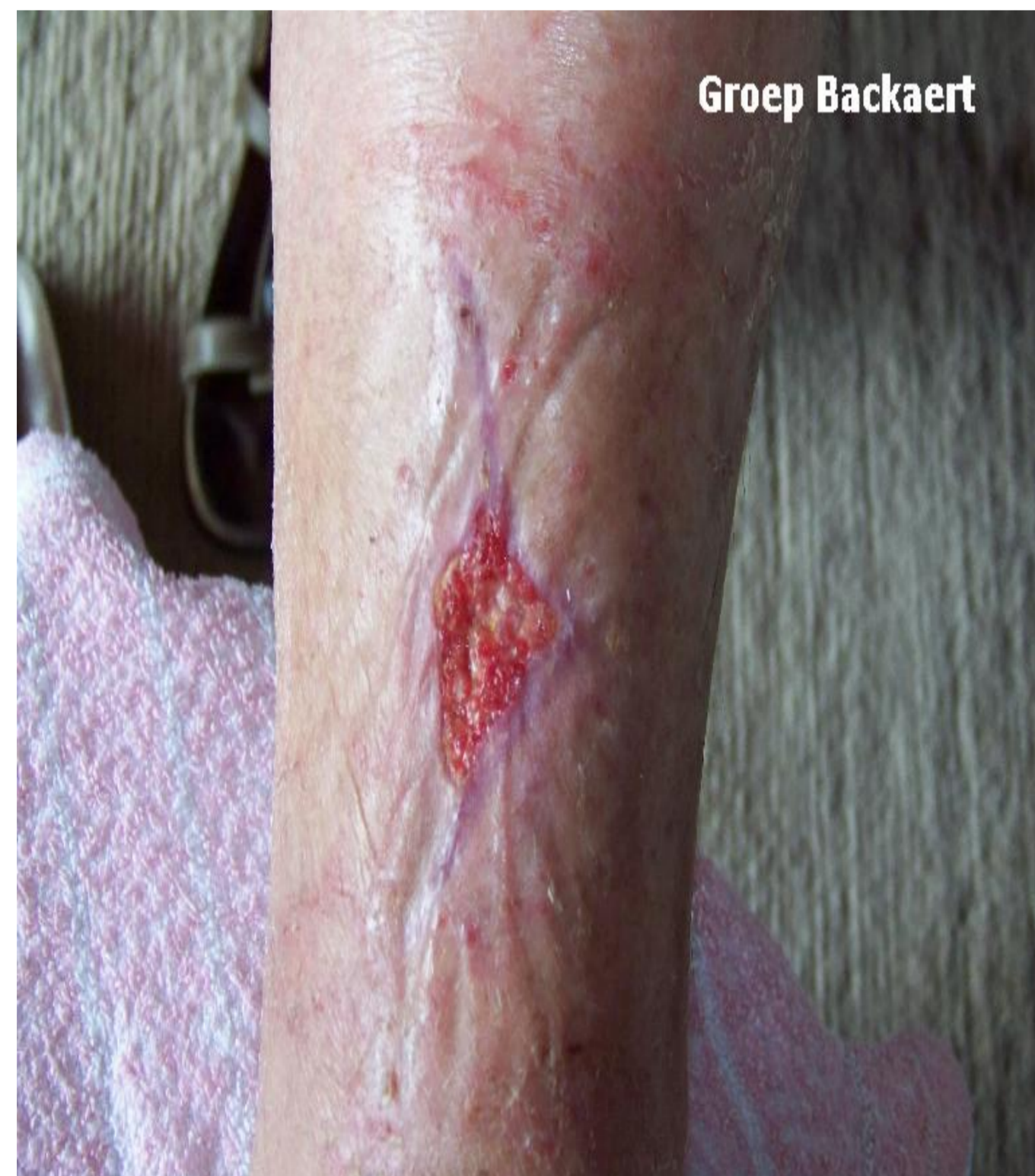

11/6/2008

T: Good granulation - red wound bed - 4cm long

I: No infection

M: Moderate exudate

E: No maceration

Good healing

Flaminal® Hydro / Flaminal® Forte support the natural wound healing and protect against infections.